# Exudative Otitis Media - Early Symptom of Junior Nasopharyngeal Angiofibroma

## Gayrat Lutfullaev<sup>1</sup> \*, Umrillo Lutfullaev<sup>1</sup>, Shakhodat Kobilova<sup>1</sup>, Nasiba Safarova<sup>1</sup>, Nigina Valieva<sup>1</sup>

<sup>1</sup>Samarkand State Medical Institute, Department of Otorhinolaryngology, Faculty of Postgraduate Education

Lutfullaev Gairat Umrillaevich Doctor of Medical Sciences, Head of the Department of Otorhinolaryngology, Faculty of Postgraduate Education.

ORCID iD https://orcid.org/0000-0002-2263-3840

Address: Uzbekistan, Samarkand, st. Amir Temur, 18, Department of Otorhinolaryngology, Faculty of Postgraduate Education; phone number (+99890) 5050095; Email: vmofotori.km@mail.ru Lutfullaev Umrillo Lutfullaevich Doctor of Medical Sciences Professor of the Department of Otorhinolaryngology, Faculty of Postgraduate Education

Kobilova Shakhodat Shokirovna Assistant of the Department of Otorhinolaryngology of the Faculty of Postgraduate Education

ORCID iD https://orcid.org/0000-0001-9221-8397

Safarova Nasiba Iskandarovna Assistant of the Department of Otorhinolaryngology, Faculty of Postgraduate Education

Valieva Nigina Karimovna Assistant of the Department of Otorhinolaryngology of the Faculty of Postgraduate Education

**Abstract:** Exudative otitis media is a polyetiological disease, often caused by a combination of several causal factors. For tumors located near the pharyngeal opening of the auditory tube, ear and auditory tube symptoms may be early manifestations.

In this article, we present a clinical case of a 14-year-old patient, where exudative otitis media is an early symptom of juvenile nasopharyngeal angiofibroma.

**Key words:** exudative otitis media, juvenile angiofibroma, ear symptoms.

#### Introduction

Nasopharyngeal angiofibroma, also known as juvenile nasal angiofibroma, is a histologically benign but locally aggressive vascular tumor of the nasopharynx that arises from the superior margin of the sphenopalatine foramen and grows in the back of the nasal cavity. It most commonly affects adolescent males (because it is a hormone-sensitive tumor). Though it is a benign tumor, it is locally invasive and can invade the nose, cheek, orbit (frog face deformity), or brain. Patients with nasopharyngeal angiofibroma usually present with one-sided nasal obstruction with profuse epistaxis.

### Conclusion.

The above observation confirms the need for a detailed examination of the nasopharynx in patients with exudative otitis media.

**Relevance.** Exudative otitis media (EMI) is a polyetiological disease, often caused by a combination of several causative factors [8]. The impact on the mucous membrane of the middle ear is not only infectious factors, but also physical (changes in barometric pressure), chemical (gastroesophageal reflux) and biological (nasopharyngeal tumors), and especially their combination leads to the development of ESO [1].

It is known that in patients with ESP, special attention should be paid to the state of the pharyngeal opening of the auditory tubes and the anatomical structures bordering on this area, since it is their pathological changes that most often lead to the development of the disease [3,6].

Obstructive dysfunction is the most common cause of ESP. It may be due to mechanical impairment of the patency of the auditory tube due to benign and malignant neoplasms of the nose, paranasal sinuses and nasopharynx [3,4,7].

With tumors located near the pharyngeal opening of the auditory tube, early manifestations can be symptoms from the ear and the auditory tube: hearing loss, ear pain, tinnitus, recurrent otitis media [2,9,10]. Sushko Yu.A. et al. (2010) describe patients with unilateral ESO who have a nasopharyngeal tumor. The only complaint in all of these patients was unilateral hearing loss and tinnitus. All this suggests that otological symptoms, in particular the accumulation of exudate in the tympanic cavity, are often the earliest signs of nasopharyngeal tumors, including juvenile nasopharyngeal angiofibroma [5].

The combination of subjective and objective signs makes it possible to suspect a pharyngeal neoplasm in most patients. In connection with the above, the development for practitioners of the shortest and most optimal clinical trial schemes for making a diagnosis and target referral to a specialist would significantly reduce the time from the first visit to the beginning of special treatment [3,4,11].

From our own observations, we give an example of exudative otitis media in juvenile angiofibroma of the nasopharynx. Clinical observation. Patient N. 14 years old, case history No. 7671/611 was admitted to the clinic with complaints of hearing loss in both ears, mainly on the left, difficulty in nasal breathing, nosebleeds.

Patients consider themselves more than 2 years old, when he began to notice hearing loss in the left ear. I went to the doctor at my place of residence. Treatment was prescribed for acute catarrhal otitis media. The hearing improved for a short time. But after a few weeks, hearing deteriorated again, after an audiological examination, a diagnosis of exudative otitis media was made. Appropriate treatment was prescribed. In addition, the patient began to notice a decrease in hearing in the right ear and difficulty in nasal breathing.

8 months after hearing loss in the left ear, nosebleeds appeared. After that, he was sent for a consultation at the clinic.

Since childhood, he was prone to colds, often had runny nose. I have never been treated in a hospital.

During examination in the clinic, hearing in both ears is reduced, more on the left by the type of sound conduction disorder (conductive hearing loss II degree), tympanometry data - type "B". The external auditory canals are free. AD - the tympanic membrane is retracted, the light cone is absent. AS - the tympanic membrane is dull gray, bluish in color, congestive hyperemia and impaired mobility of the tympanic membrane, smoothness of the identification points, the level of fluid in the tympanic cavity are noted (Fig. 1).

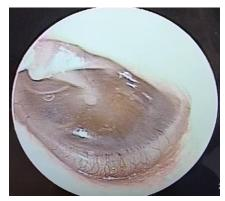

Fig. 1 Otoscopic picture of exudative otitis media

Breathing through the nose is difficult, more through the left side of the nose. The nasal passages are filled with mucus. The posterior parts of the left half of the nose are obturated with cyanotic lumpy tissue. With a digital examination of the nasopharynx, a dense, immobile tuberous formation is palpated. With posterior rhinoscopy, the nasopharynx is occupied by a cyanotic formation. The left choana is completely covered, the right half. Nasopharyngeal fibroendoscopy revealed an asymmetric infiltrate in the left nasopharynx region with a small tuberous surface.

In connection with the detected changes in the nasopharynx, the patient was referred for CT. A series of computed tomograms revealed a tumor of the nasopharynx with spread into the nasal cavity, orbit, pterygomandibular fossa, with destruction of the wing of the main bone (Figure 2).

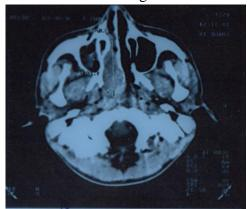

Fig. 2 Computer tomogram of patient N., tumor of the nasopharynx

The patient was successfully operated on. The result of histological examination No. 0061/67 angiofibroma of the nasopharynx (Fig. 3).

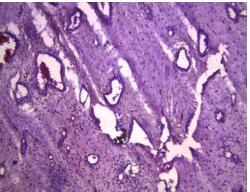

Fig. 3 Microdrug juvenile angiofibroma (staining with hematoxylin-eosin, magnification x160)

**Conclusion.** Our studies have shown that exudative otitis media occurs already in the early stages of juvenile nasopharyngeal angiofibroma. Therefore, we believe that in patients with long-term dysfunction of the auditory tube, it is necessary to conduct a detailed examination of the nasopharynx, since tubular dysfunction can be one of the earliest, sometimes the only symptoms of such a formidable disease as juvenile angiofibroma of the nasopharynx.

#### REFERENCES

- 1. Burmistrova, T.V. / Etiopathogenetic aspects of exudative otitis media: Author's abstract. dis. Candidate of Medical Sciences // Moscow, 2006. –P.22
- 2. Ikromov M.K. / Modern ideas about juvenile angiofibroma of the base of the skull // Bulletin of Avicenna volume 21,  $N_2$ 3, 2019, -P.489-495
- 3. Kobilova Sh.Sh., Lutfullaev G.U., Ortikov A.A. / Nasal, ear, neurological symptoms and comparative assessment of methods for diagnosing benign nasopharyngeal tumors // Problems of Biology and Medicine No. 5 (122), 2020, -P. 60 -63
- 4. Lutfullaev G.U. / Diagnostics and treatment of benign tumors of the pharynx. Dis. Doctor of Medical Sciences // Tashkent, 2012, -P. 65-68
- Lutfullaev G.U. / Clinic, diagnostics and modern methods of treatment benign tumors of the nasal cavity and paranasal sinuses. Dis. k-that medical sciences // Tashkent, 2004 -P. 82
- 6. T.V. Zolotova et al. / One-stage sanitation of the nasopharynx and tympanic cavity in recurrent exudative otitis media // Universum: medicine and pharmacology: electron. scientific. zhurn. 2016. No. 9 (31). URL: https://7universum.com/ru/med/archive/item/3631
- 7. Preobrazhensky H.A., I.I. Goldman / Exudative otitis media // Moscow, Medicine, 1987. –S. 192
- 8. I. V. Savenko and others / Exudative otitis media: a brochure on the discipline "Otorhinolaryngology" for otorhinolaryngologists, otorhinolaryngologists audiologists, therapists, pediatricians, general practitioners // St. Petersburg, Dialogue, 2010. –P.81
- 9. Ghazizadeh M., Mokhtarifar F. /Endoscopic Removal of a Rare Case of Extranasopharyngeal Angiofibroma: A Case Report and Review Article// Journal of Minimally Invasive Surgical Sciences: 7 (1), 2018
- 10. Mohanty S., Gopinath M., Subramanian M. /Benign Tumours of Nasopharynx—Revisited// Indian J Otolaryngol Head Neck Surg. 65 (Suppl 1): 2013, P.22–25
- 11. Jasur A. Rizaev, Ezozbek A. Rizaev, N.N. Akhmadaliev. Current View of the Problem: A New Approach to Covid-19 Treatment. Indian Journal of Forensic Medicine & Toxicology, October-December 2020, Vol. 14, No. 4. PP 7341-7347
- 12. Rizaev, J.A., Ashirov, Z. Quality management of medical care in the dermatovenerological service based on rational planning of professional activities of dermatovenerologists. European Journal of Molecular and Clinical Medicine7(2), c. 2996-3002
- 13. Rizaev Jasur, Kubaev Aziz. Preoperative mistakes in the surgical treatment of upper retro micrognatia. International Journal of Pharmaceutical Research | Jan Mar 2020 | Vol 12 | Issue 1. P. 1208-1212.
- 14. Sh.Ziyadullaev, J.Rizaev, I.Agababyan, J.Ismailov h, S.Yuldashev. The effect of budesonide on the quality of life in patients with bronchial asthma. European Journal of Molecular & Clinical Medicine. ISSN 2515-8260 Volume 7, Issue 2, 2020 Pages 1760-1766
- 15. .Ziyadullaev, S., Elmamatov, O., Raximov, N., Raufov, F. Cytogenetic and immunological alterations of recurrent bladder cancer. European Journal of Molecular and Clinical Medicine7(2), c. 1877-1883
- 16. Mavlyanov F.Sh. Muhammadiev H.Kh Shukurov F.M. Kamolov S.Zh. Laparoscopy in the complex treatment of severe acute pancreatitis European jornal of Molecular & Clinical Medicine. Volume 07.P.3003-3007.
- 17. Mavlyanov F, Mavlyanov Sh, Shirov T, Khayitov U. Program For Diagnosing The Degree Of Urodynamic Disorders And Kidney Functions And Determining Tactics Of Managing Children With Obstructive Uropathies. *European Journal of Molecular & Clinical Medicine*, 2020, Volume 7, Issue 3, Pages 2546-2554